Red: Non-acral cutaneous melanoma(n=62)
Blue: Mucosal (n=13)



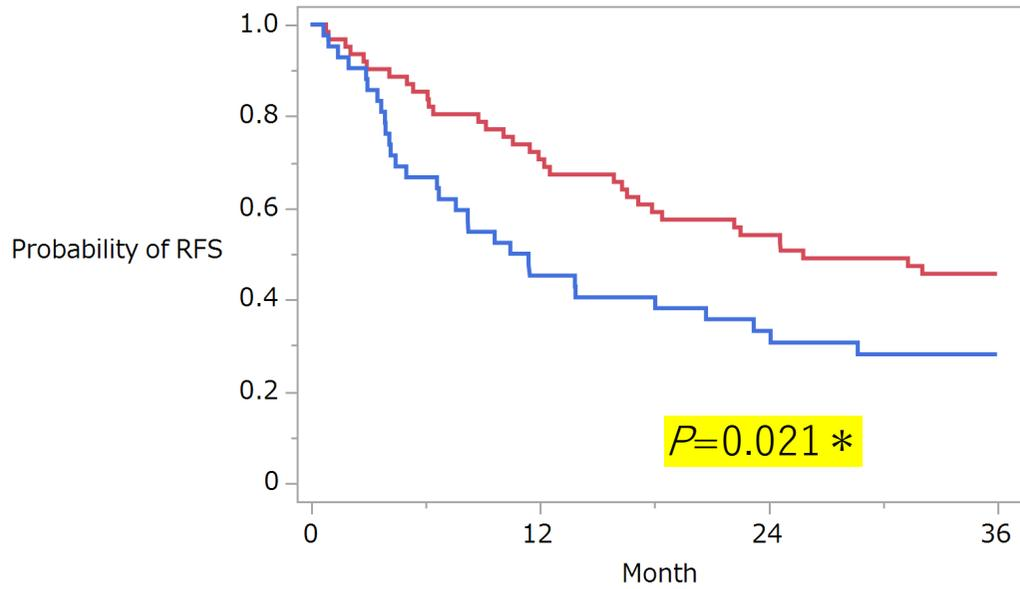

Red: Non-acral cutaneous melanoma(n=62)
 Blue: Acral melanoma(n=42)



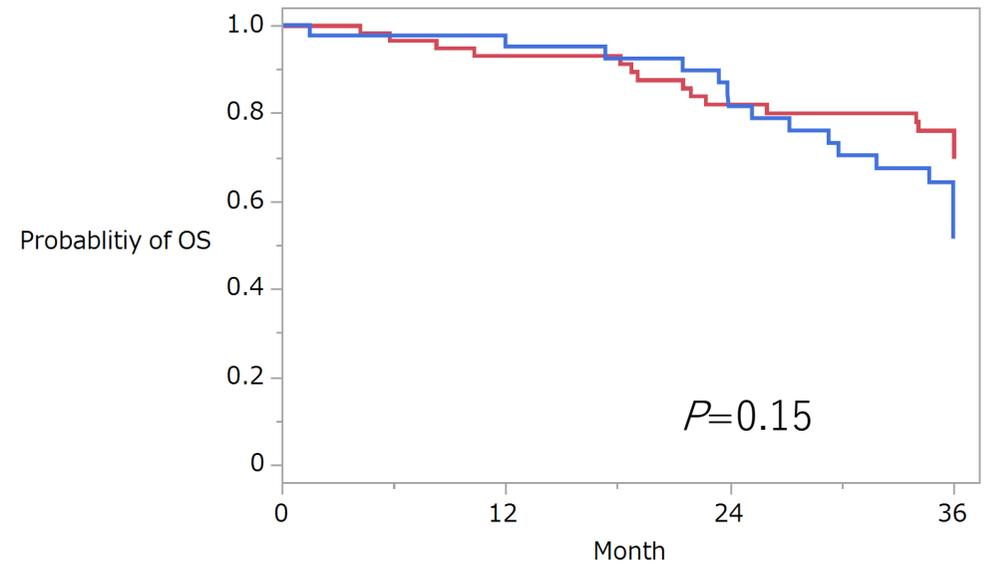

Red: Non-acral cutaneous melanoma(n=62)
 Blue: Acral melanoma(n=42)



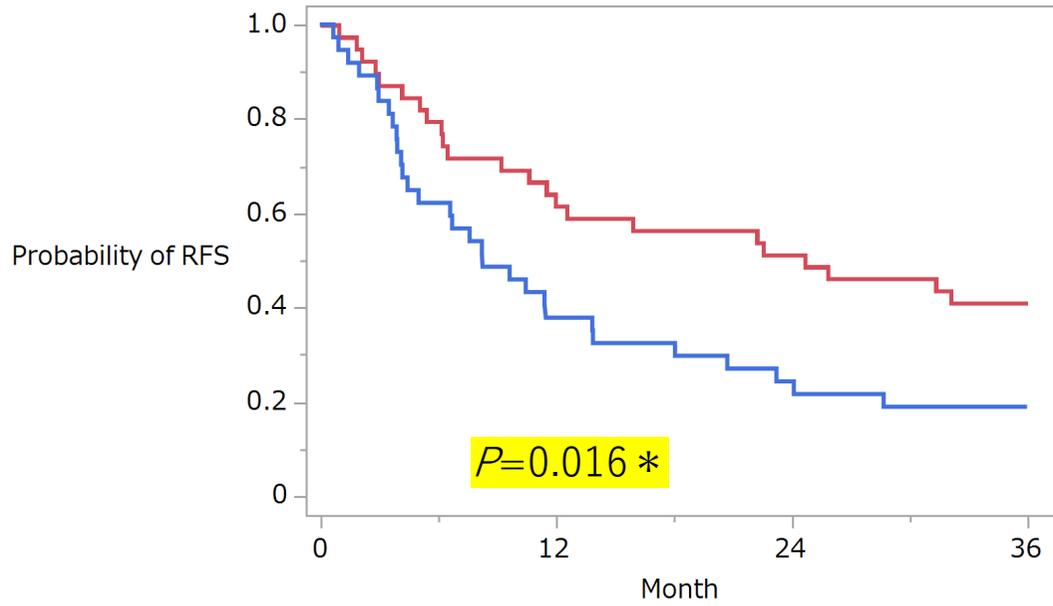

Red: Non-acral cutaneous melanoma(n=39)
 Blue: Acral melanoma(n=37)



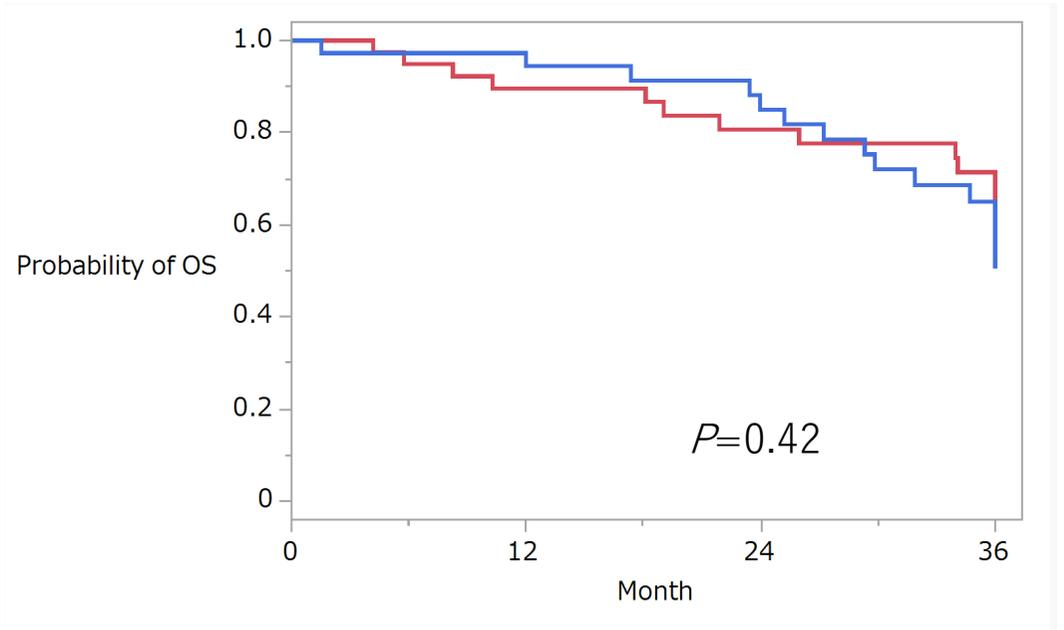

Red: Non-acral cutaneous melanoma(n=39)
 Blue: Acral melanoma(n=37)



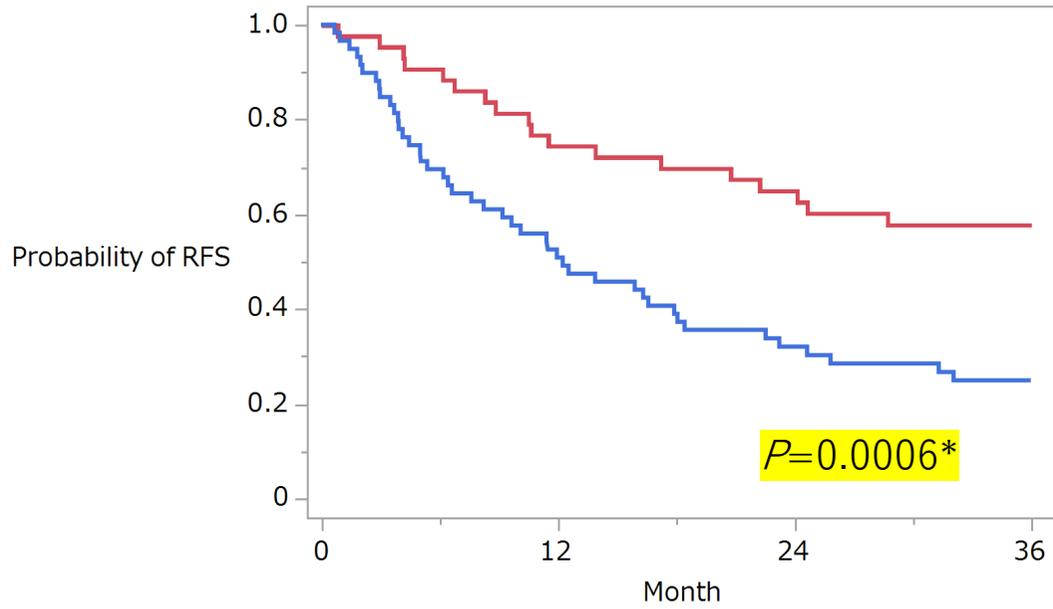

Red: Cutaneous melanoma TT < 4mm (n=52)
 Blue: Cutaneous melanoma TT ≥ 4mm (n=51)



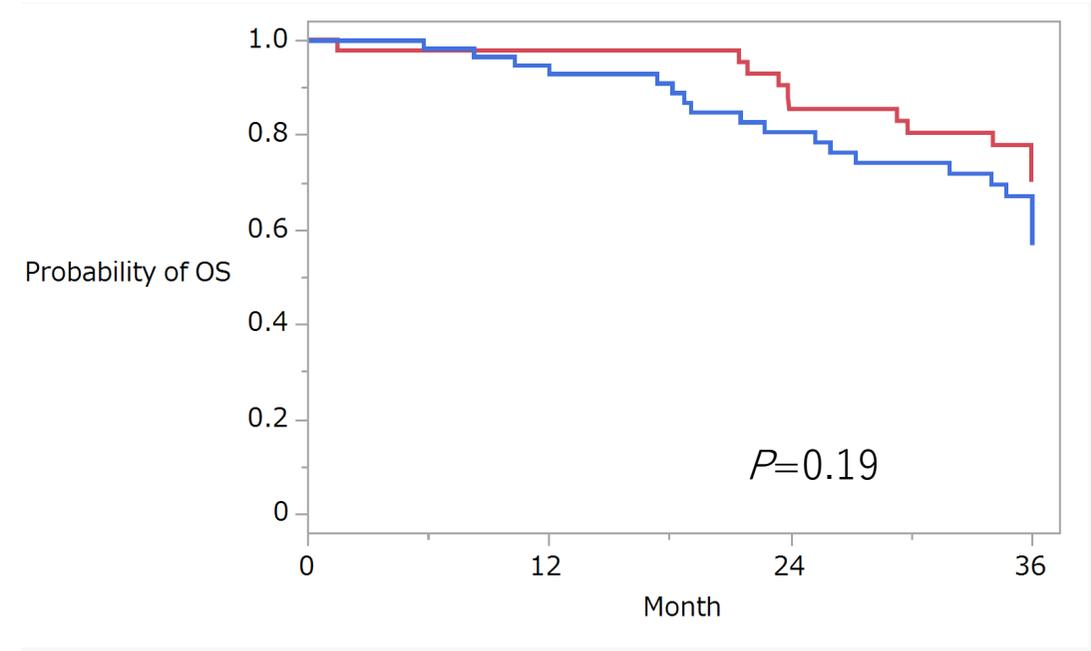

Red: Cutaneous melanoma TT < 4mm (n=52)
 Blue: Cutaneous melanoma TT ≥ 4mm (n=51)



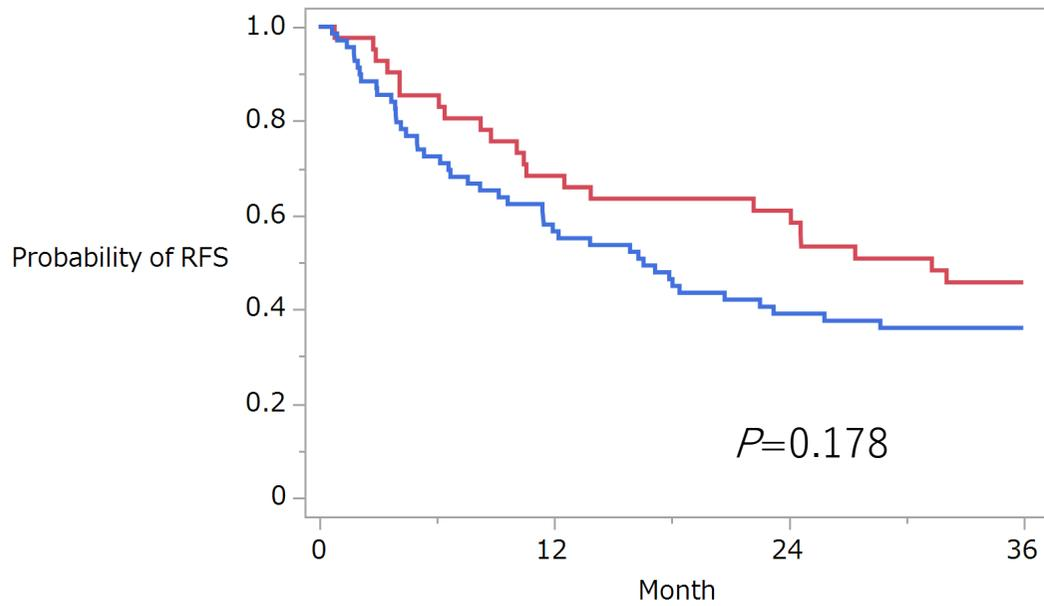

Red: Cutaneous melanoma without ulcer (n=41)
 Blue: Cutaneous melanoma with ulcer (n=62)



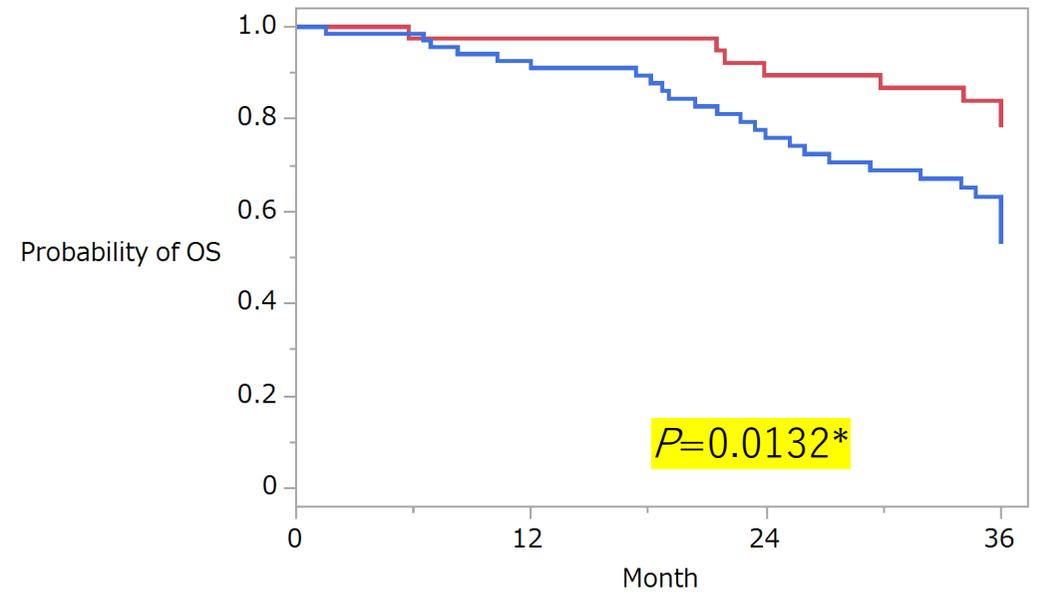

Red: Cutaneous melanoma without ulcer (n=41)
 Blue: Cutaneous melanoma with ulcer (n=62)



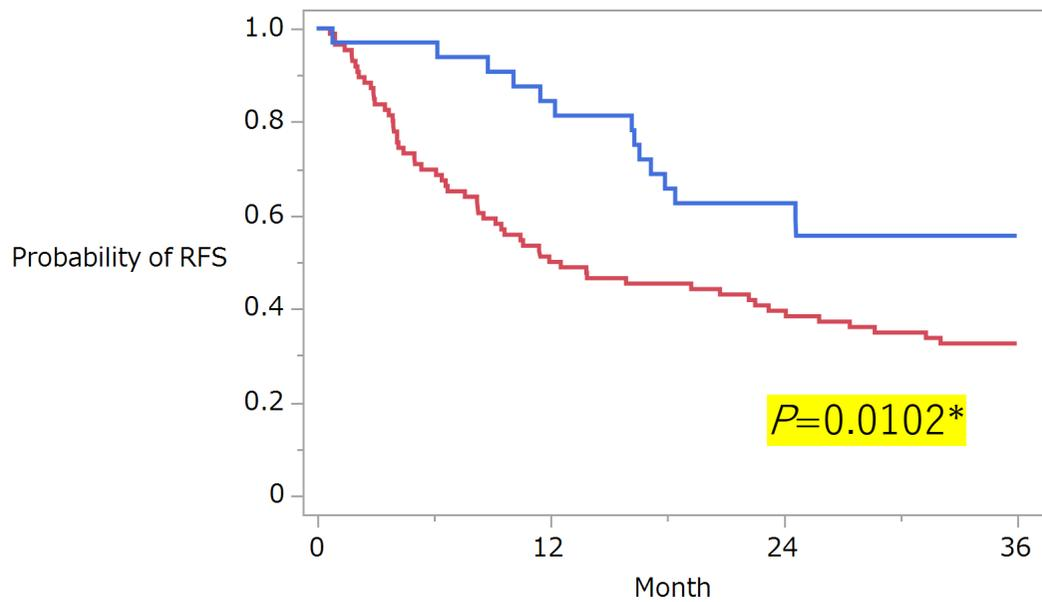

Red: BRAF陰性例 (n=86)
 Blue: BRAF陽性例 (n=33)



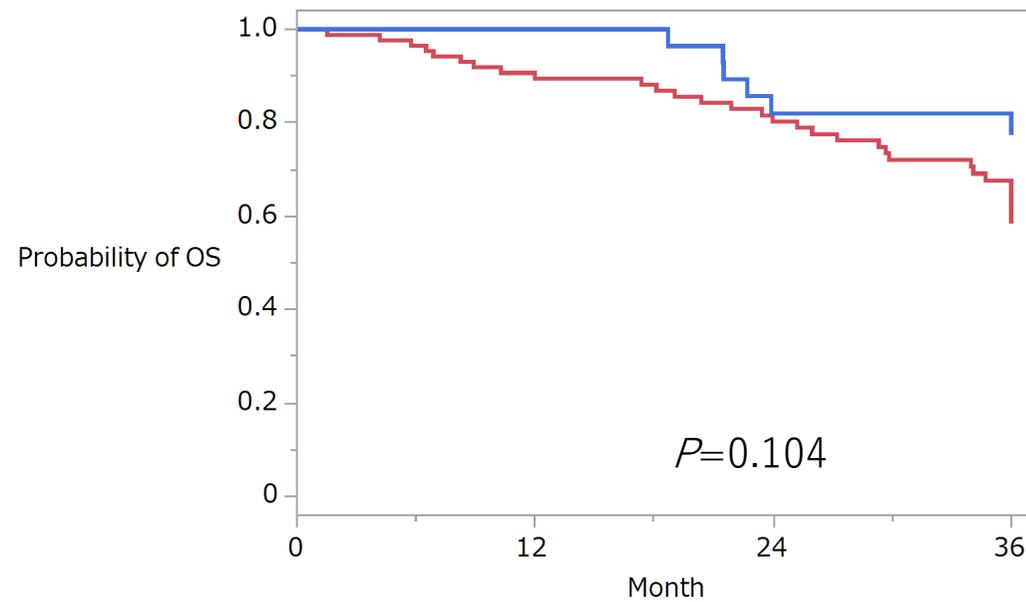

Red: BRAF陰性例 (n=86)
 Blue: BRAF陽性例 (n=33)